

A microscopic image of a heart cross-section. The central area is stained bright red, indicating an infarcted region. The surrounding tissue is stained pink and purple, showing cellular structures. The overall appearance is that of a histological section of cardiac tissue.

WE

REGENERATION

WWW.WCRM-LEIPZIG.COM



**ABSTRACT
DEADLINE**
JUNE 11, 2013



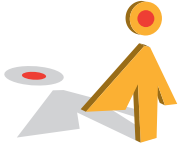

world conference on **regenerative medicine**

[Germany | Leipzig]

October 23–25, 2013

www.wcrm-leipzig.com

ADVANCES IN

Cell and Immunotherapy * Stem Cells * Cell and Tissue Engineering * Biomaterials and Tissue Interaction * Models of Regeneration * Molecular Mechanisms of Regeneration * Diagnostic and Imaging of Regeneration * Regulatory Affairs

REGENERATION OF

Neurological Disorders * Autoimmune Disorders * Cardiac and Vascular Disorders * Cancer (Oncology) * Bone and Cartilage * Skin and Soft Tissue * Liver, Lung and Kidney

ORGANIZING INSTITUTIONS



UNIVERSITÄT LEIPZIG